

Content available at: <https://www.ipinnovative.com/open-access-journals>

IP Indian Journal of Neurosciences

Journal homepage: <https://www.ijonline.org/>

Case Report

A rare case of radiologically diagnosed Pelizaeus-Merzbacher's disease (PMD) in a female infant

Tania Dharni^{1*}, Sandeep Aggarwal¹, Manmeet Kaur Sodhi¹, Vaibhav Oberoi², Pinki Meena¹, Asgar Ali¹, Nilesh Patidar¹, Ratul Khanna¹

¹Dept. of Pediatrics, Govt. Medical College, Amritsar, Punjab, India

²Dept. of Neurology, Govt. Medical College, Amritsar, Punjab, India



ARTICLE INFO

Article history:

Received 27-06-2024

Accepted 28-08-2024

Available online 03-10-2024

Keywords:

PelizaeusMerzbacher disease
Dysmyelination
Neurodevelopmental delay
Genetic Testing

ABSTRACT

Pelizaeus-Merzbacher disease (PMD) is a rare X-linked dysmyelinating disorder caused by mutations in the PLP1 gene. Typically affecting males, PMD can also manifest in females due to skewed X-inactivation. Early diagnosis is crucial for managing the disease, with MRI serving as a potential alternative to genetic testing in resource-limited settings. We report the case of an 11-month-old female infant presenting with regression of developmental milestones. Initially, the infant achieved appropriate milestones but later exhibited impaired motor functions and reduced interest in toys. Routine laboratory tests were normal. MRI revealed bilaterally symmetrical T2/FLAIR hyperintense and T1 hypointense signal alterations in the cerebral white matter and brainstem, suggestive of PMD. Genetic testing was unavailable due to financial constraints. The patient's two elder sisters, aged 9 and 10, also exhibited neuroregression and were bedridden, hinting at a genetic link. Diagnosis was based on characteristic MRI findings, as genetic testing was inaccessible. Differential diagnoses, including Salla disease and other leukodystrophies, were ruled out via imaging. Management involved a multidisciplinary approach, incorporating play therapy, speech therapy, physiotherapy for spasticity, and behavioral therapy. Parents were counseled on seizure management and potential antiepileptic use. Emerging treatments like stem cell therapy are under investigation. This case underscores the importance of MRI in diagnosing PMD, especially in settings where genetic testing is impractical. We advocate for the use of brain imaging in early diagnosis to improve patient outcomes through timely supportive therapy. Recognizing PMD in females, though rare, is essential for comprehensive care.

This is an Open Access (OA) journal, and articles are distributed under the terms of the [Creative Commons Attribution-NonCommercial-ShareAlike 4.0 License](https://creativecommons.org/licenses/by-nc-sa/4.0/), which allows others to remix, tweak, and build upon the work non-commercially, as long as appropriate credit is given and the new creations are licensed under the identical terms.

For reprints contact: reprint@ipinnovative.com

1. Introduction

Our primary objective is to report and create awareness about Pelizaeus-Merzbacher disease, a dysmyelinating X-linked inherited disorder that can occur in females also and a possible reason can be an X-linked recessive inheritance pattern by gene mutation and skewed X inactivation.^{1,2} The secondary objective is to underscore the significance of radiological diagnosis as a potential

alternative to confirmatory genetic testing. Early diagnosis through MRI can help manage the patient in a better way by alleviating the anxiety of parents and working toward the best patient outcomes through supportive therapy. Pelizaeus-Merzbacher's disease (PMD) is a rare X-linked inherited disorder caused by mutations in PLP1, the gene for protein lipoprotein (PLP), the major protein of CNS myelin.³ PMD, is different from leukodystrophies like metachromatic leukodystrophy, adrenoleukodystrophy, and multiple sclerosis, as it is a dysmyelinating rather than a demyelinating disorder. In demyelinating disorders, myelin

* Corresponding author.

E-mail address: taniadharni@gmail.com (T. Dharni).

is formed, deposited around the axons, and then destroyed later. In dysmyelinating disorders such as PMD, normal myelination does not occur.⁴ In this disease the body doesn't produce enough myelin to protect the nerves thereby resulting in various neurological symptoms like impaired motor development with progressive spasticity, ataxia, choreoathetoid movements, dysarthria, and nystagmus. PMD affects males more than females and there are very few reported cases of females affected with PMD.

2. Case Presentation

An 11-month-old female infant presented to the pediatric department with a history of regression of milestones over the last 2 months. According to the attendants, the infant has previously achieved milestones in all the domains of development appropriate for age up to 9 months. The infant lost the ability to stand without support and now only partial neck holding is present. The infant had previously achieved a pincer grasp but does not reach for objects now and shows no interest in toys. The general physical examination was normal. In the investigation, routine complete blood count (CBC), kidney function test (KFT), liver function test (LFT), and electrolytes were normal. MRI was done and T1WI, T2WI, FLAIR, DWI, and SWI sequences were exploited in axial, sagittal, and coronal planes. Bilaterally symmetrical altered signal intensity areas are seen involving subcortical & deep white matter of B/L cerebral hemispheres with involvement of subcortical U-fibres as well as internal & external capsule along with ventral brainstem showing T2/FLAIR hyperintense & T1 hypointense signal. (Figure 1) Genetic testing is not done due to financial and availability issues. On further evaluation, similar complaints of neuroregression were present in 2 other siblings, both females delivered at term (1st delivery via Normal vaginal birth and the other via lower segment cervical section). In all 3 scenarios, there are no significant birth events and an uneventful antenatal period with no prior complaints. Both the elder siblings (female) are bedridden and completely dependent on other members of the family— The eldest sibling is 10 years, and the younger sibling is 9 years of age. Mother had a history of 2 spontaneous abortions at 2nd and 3rd month periods of gestation, for which no workup was done.

3. Discussion

Pelizaeus-Merzbacher disease (PMD) is an X-linked recessive disorder which occurs due to defects in the gene PLP1. Most females harboring heterozygous PLP1 abnormalities are asymptomatic. However, because of abnormal patterns of X-chromosome inactivation, some female carriers can be symptomatic.⁵ Our case sheds light on a rare case of PMD in a female infant. We propose that the patient's mother most likely has the affected X-

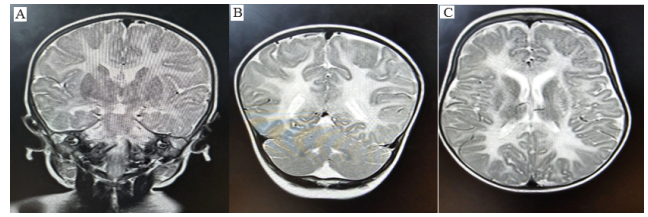

Figure 1: A, B and C show Coronal and Axial T2WI showing a lack of white matter volume along with bilaterally symmetrical T2/FLAIR hyperintensity involving periventricular and subcortical white matter of bilateral cerebral hemispheres with involvement of subcortical u-fibers and internal capsule.

linked gene which the patient obtained in an X-linked recessive inheritance with a skewed X inactivation. Also, our case report highlights the importance of performing brain imaging for early disease diagnosis.^{6,7} Genetic testing is expensive and difficult in resource-limited settings. Our case was diagnosed with distinctive brain MRI findings seen in PMD only. Hence, radiological imaging of the brain is recommended as an alternative to genetic testing. There is no treatment available for the disease. The management of the disease involves a multidisciplinary approach taking care of various milestones through play/occupational therapy, hearing assessment followed by speech therapy, physiotherapy for contractures or spasticity, and behavioral therapy. The parents should be counseled for seizure control and antiepileptics if and as needed. There is current research going which incorporates stem cell therapy as a potent cure for the disease.⁸

Some important differential diagnoses of PMD including Salla disease, leukodystrophies, such as Metachromatic leukodystrophy, Adrenoleukodystrophy, Krabbe disease, Cockayne disease, and Canavan disease were ruled out based on characteristic MRI findings. However, Salla disease may manifest with nystagmus in the first months of life, as well as hypotonia and cognitive impairment. MRI reveals arrested or delayed myelination.⁹ MRI scans in adrenoleukodystrophy usually reveal a disease-based regional predilection for associated abnormalities (eg, occipital white matter in adrenoleukodystrophy, frontal white matter in metachromatic leukodystrophy).¹⁰ Kinoshita M et al reported a three-year-old female patient with a chief complaint of developmental delay. Apart from poor eye contact, the physical examination was normal. Since no chromosomal evaluation was performed, a chromosomal microarray testing was performed. A review of the geneticist report indicated that the patient carries a deletion of at least 2.26 Mb within the cytogenetic band Xq22.1 to Xq22.2 which is known to contain 39 genes. Out of the 39 genes, proteolipid protein 1 is associated with a known clinical disorder- Pelizaeus Merzbacher Disease.¹¹ Gagan et al reported that even a female child with microcephaly, neurodevelopmental

delay, neurodevelopmental regression, ataxia, and decreased scholastic performance can be considered as PMD and subsequently confirmed by MRI that showed generalized demyelination along with atrophy of cerebrum and cerebellum. However, it is best confirmed by genetic study.¹² One limitation of our case report is the nonavailability of genetic testing at our hospital.

4. Conclusion

This case report presents a rare instance of PMD in an 11-month-old female, underscoring the necessity of early radiological diagnosis through MRI in resource-limited settings where genetic testing is not feasible. Distinctive MRI findings in PMD can facilitate timely diagnosis, enabling better patient management and alleviating parental anxiety. This case emphasizes the importance of considering PMD in differential diagnoses of neurodevelopmental regression even in females and advocates for the role of MRI as a vital diagnostic tool in identifying PMD, especially when genetic testing is unavailable.

5. Author Contributions

We take full responsibility for my substantial contributions to this work. This includes involvement in the conception and design of the study, acquisition and analysis of data, interpretation of results, and drafting of the manuscript. Additionally, we have been actively engaged in substantively revising the work to ensure its accuracy and integrity. Our dedication and efforts have played a pivotal role in shaping the outcome of this project.

6. Source of Funding

None.

7. Conflicts of Interest

The authors declare no conflicts of interest.

-


References


1. Brender T, Wallerstein D, Sum J, Wallerstein R. Unusual Presentation of Pelizaeus-Merzbacher Disease: Female Patient with Deletion of the Proteolipid Protein 1 Gene. *Case Rep Genet.* 2015;p. 453105. doi:10.1155/2015/453105.
2. Krepis P, Nikolaidou, Maritsi M, Hypotonia DS. Nystagmus and Hypomyelination in a 9-Month Female Infant: Diagnosing Pelizaeus-Merzbacher Disease Outside the Usual Inheritance Patterns. *J Neurol Disord.* 2016;4(6). doi:10.4172/2329-6895.1000301.
3. Garbern JY. Pelizaeus-Merzbacher Disease: Genetic and Cellular Pathogenesis. *Cell Mol Life Sci.* 2006;64(1):50–65.

4. Takanashi J, Sugita K, Tanabe Y, Nagasawa K, Inoue K, Osaka H, et al. MR-revealed myelination in the cerebral corticospinal tract as a marker for Pelizaeus-Merzbacher's disease with proteolipid protein gene duplication. *AJNR Am J Neuroradiol.* 1999;20(10):1822–8.
5. Yamamoto Shimojima K, Imaizumi T, Aoki KYY, Inoue K, Kaname T, Okuno Y, et al. Elucidation of the Pathogenic Mechanism and Potential Treatment Strategy for a Female Patient with Spastic Paraplegia Derived from a Single-Nucleotide Deletion in PLP1. *J Hum Genet.* 2019;64(7):665–71.
6. Naseebullah, Siddiqui M, Saeed S, Chaudary Y. A rare case of Pelizaeus Merzbacher Disease in a female patient diagnosed radiologically. *J Pak Med Assoc.* 2014;64(11):1313–4.
7. Journal H, Roussey M, Gandon Y, Allaire C, Carsin M, Marec B, et al. Magnetic Resonance Imaging in Pelizaeus-Merzbacher Disease. *Neuroradiology.* 1987;29(4):403–5.
8. Xia J, Wang L. Pelizaeus-Merzbacher disease: Molecular diagnosis and therapy. *Intractable Rare Dis Res.* 2013;2(3):103–5.
9. Gupta J, Reddy N, Mankad K, Kabra U, Bhandari A, Bagarhatta M, et al. Teaching NeuroImage: A New Imaging Finding in a Boy with Salla Disease Caused by a Pathogenic Variant in the SLC17A5 Gene. *Neurology.* 2023;101(14):631–2.
10. Thakkar RN, Patel D, Kioutchoukova IP, Al-Bahou R, Reddy P, Foster DT, et al. Leukodystrophy Imaging: Insights for Diagnostic Dilemmas. *Med Sci (Basel).* 2024;12(1):7. doi:10.3390/medsci12010007.
11. Kinoshita M, Roston W. Rare Case of Female with Pelizaeus Merzbacher Disease due to Deletion of Proteolipid Protein 1. *JNMA J Nepal Med Assoc.* 2018;56(214):967–9.
12. Gagan D, Kumar S, Bhattacharya P, Kaur S. Pelizaeus-Merzbacher Disease in a 4-Year-Old Female Child: "A Rare Case Report". *Glob Pediatr Health.* 2023;10. doi:10.1177/2333794X231157979.

Author biography


Tania Dharni, Resident  <https://orcid.org/0009-0008-2796-5749>

Sandeep Aggarwal, Assistant Professor  <https://orcid.org/0000-0003-0656-2939>


Manmeet Kaur Sodhi, Professor and Head  <https://orcid.org/0009-0008-2342-1621>

Vaibhav Oberoi, House Physician  <https://orcid.org/0009-0003-4358-494X>

Pinki Meena, Resident  <https://orcid.org/0009-0001-5209-3021>

Asgar Ali, Resident  <https://orcid.org/0009-0004-5308-0320>

Nilesh Patidar, Resident  <https://orcid.org/0009-0008-5280-1500>

Ratul Khanna, Resident  <https://orcid.org/0009-0008-1586-4473>

Cite this article: Dharni T, Aggarwal S, Sodhi MK, Oberoi V, Meena P, Ali A, Patidar N, Khanna R. A rare case of radiologically diagnosed Pelizaeus-Merzbacher's disease (PMD) in a female infant. *IP Indian J Neurosci* 2024;10(3):171-173.