

Content available at: <https://www.ipinnovative.com/open-access-journals>

IP Indian Journal of Neurosciences

Journal homepage: <https://www.ijonline.org/>

Original Research Article

Is there any connexion amid clinico-radiological outcomes in r-RMS diseased conditions: A study with DTI and MR Imaging – Part I

Venkateshwarla Rama Raju^{1,2,3*}¹CMR College of Engineering & Technology, Affili.: Jawaharlal Nehru Technological University JNTU, Hyderabad, Telangana, India²CMR Institute of Medical Sciences, and CMR Hospital, Kandlakoya, Hyderabad, Telangana., India³Nizam's Institute of Medical Sciences, NIMS Hospital, Hyderabad, Telangana, India

ARTICLE INFO

Article history:

Received 27-07-2024

Accepted 29-08-2024

Available online 03-10-2024

Keywords:

Correlation

clinical and radiological findings

reverting (relapsing) remitting

multiple sclerosis

ABSTRACT

Introduction: Multiple—sclerosis (MS) is a continual, persistent and repetitive disease pretending the central nervous system(CNS) characterized by recurring and reiterated occurrences of neuronal issues which are subsequently decrease stages. The prevalent MS is termed as Reverting (regressive, or relapsing)-remitting MS, i.e., r-RMS, in which, diseased encounter a cycle-of-symptom(CoS) eruptions (or flare-ups) plus successive resurgence cycles or episodes.

Objective: To find the correlation among the clinical plus radiological findings in revert, also implement through degenerating MS diseased conditions remittently.

Materials and Methods: Thirty subjects with their mean—value($\pm$ SD) of 28.27($\pm$ 6.85) years (age ranging as of 18-40), male - female, who were diagnosed as R-RMS (as per Mc Donald criterion). DTI/f-MRI tools were applied for finding the brains anatomical/structural at micro-nano-levels and functional changes underlying the clinical manifestations-of MS.

Findings: The percentage-of revert (or relapse, RR) plus lesional weight were correlated at baseline, following a year plus next 2years, there was more RRs correlated with greater lesional-weight(load, statistically significant, $P \leq 0.0037$), visual system affection, plus score-of-EDSS as snowballing lesional-weight of MS plaques were allied with cumulation (EDSS-score: $p < 0.029$). There was no correlation($p \leq 0.029$) amongst RR, pyramidal-warmth, cervical, cerebellar—sphincteric, 'brain-stem' followed by superficial sensory-motor systems. Significant correlations were found amid scores-of- EDSS and many diffusion-tensor-imaging(DTI) limits(parameters) within the usual-seeming grey matter plus areas-of-lesions(or plaques), signifying that DTI might detect anatomical-structural subcortical changes at microlesion-levels and deep brain structures variations analogous to 'clinical—disability'. DTI changes were also seen in brain-regions (corpus-callosum, frontal-lobes, cerebellum, cingulum, plus corticospinal-tracts) which were correlated in larger RRs plus higher disability.

Conclusions: DTI/f-MRI tools giving insights at the brains anatomical/structural at micro-nano-levels and functional changes underlying the clinical manifestations-of MS. Our findings features, pinpoint and highlights composite connections amid lesion issue, neural-deficits, also gray-matter (integrity) reliability that develops throughout the disease-course.

This is an Open Access (OA) journal, and articles are distributed under the terms of the [Creative Commons Attribution-NonCommercial-ShareAlike 4.0 License](#), which allows others to remix, tweak, and build upon the work non-commercially, as long as appropriate credit is given and the new creations are licensed under the identical terms.

For reprints contact: reprint@ipinnovative.com

1. Introduction

Multiple—sclerosis(MS) is a central nervous system (CNS) disorder(autoimmune) caused by lesions, the discrete zones

* Corresponding author.

E-mail address: drvenkateshwararr@gmail.com (V. R. Raju).

of brain distressed through MS and all through CNS. The very distinctive lesions are main (central-focal) regions of demyelination and infection within the grey-matter recognized on MR imaging. White-matter plus cortical-and-subcortical lesions too exhibit. Following the critical (acute-sensitive) provocative-phase, its lesions might arrive a continuing-state which may consist of re-myelination, tenderness determination, tenacity exclusive of overhaul (restoration), or-else a blazing (ablaze)state wherein redness plus myeline deterioration (degeneration) exist. significantly exploration supported the function-of T-cells in the advancement of infection and de myelination within the multiple sclerosis. Infection plus neuro degeneration is detected in diverging measures in persons suffering with MS at the disease on set also might switch in individuals over a period-of-time.^{1–5}

In the primary stages of RR-course, the pathology/pathophysiology is exhibited by significant de myelination also a changing degree-of axonal-loss plus reactive-gliosis.^{2,6–10} Subjects, i.e., diseased conditions usually, exhibit through the prime seditious signs which encompass de myelinated—axons, condensed numerous oligo dendrocytes, astrocyte explosion by the succeeding-gliosis, bisected-axons, plus peri-venular also parenchymal permeates (i.e., Infiltrates) of lymphocytes and macro phages.^{3,11} Within the advanced course, MS is subjugated through the diffuse-white and grey-matter wither/atrophy plus considered with inferior and low-quality tenderness and micro glial stimulation at the sign boundaries collective through the prolix/diffuse helical or spiral-injury of the usual-appearance grey-silver (i.e., white)matter outer plaque.^{2,12}

So, the plague clinical signs of MS are gritty through meticulous neuro anatomical site-of-plaque; the illness existence fundamentally detected by the appearance of signs/symptoms plus ascribable scratches of grey-matter, plus analysis is maintained and reinforced by lab-testing's joint through elimination of circumstances that imitates the MS.^{13–15} A insignificant prediction of detected diseased subjects(patients) is largely linked through various factors/parameters, for example, older-age at the on-set plus a enormous number-of-relapses throughout the initial limited years. Though ailment rests fatal or terminal, various analyses presently endorsed authorized are capable of moderate disease-course plus developing and recovering the quality-of-life(QoL) for diseased conditions (i.e., the patients).^{3,15–19}

Diagnosis are derived a code of quantifiable-findings, through the various imaging-modalities, plus lab data using modern diagnostic-criterion (i.e., the modified Mc Donald Criterion). Diagnosis is derived through the proof of distribution of the ms-disease features in the spatio-temporal regions.²⁰ The distribution in space-index indicates the phantom (existence)of-lesions within the different c n s

anatomical/structural positions consist of infra tentorial, juxt a cortical, cortical, peri ventricular, plus spinalcord.²¹ Such type of lesions can be detected whichever in multiple -clinical, and/or diagnostics events connecting singular zones within the central nervous system, various T2 - hyper intense lesions over the images (CAT, MRI,f-MRI,PET, etc.), or-else both.²² The distribution in time-index indicates the growth of modern-lesions over a period of time. The functional/magnetic resonance imaging might exhibit the distribution within time-period done the concurrent manifestation of gadolinium-augmenting and improving (severe) plus non-augmenting-lesions (constant) once or progress-of a novel T2-lesions on continuation imaging(MRI). The distribution in the interval might be derived through the numerous discrete clinical-hits. In diseased by a particular clinicaldose, the occurrence of cerebro spinal fluid—exact oligo clonal-bands might achieve the standard of distribution in time-period, since it dependably designates intrathecal anti body amalgamations too linked by developed risk-of a second attack.^{4,21,22}

Fractional anisotropy (FA, one of the DTI quantitative indices) evaluates widespread tissue damage outside the lesions seen through the standard f-MRI which procedures the directionality/directivity of dispersion within the soft-tissue.²³ The micro anatomical-structural variations within the normal appearing white matter, i.e., NAWM in the initial phases of the MS distinguished (sensed) by the diffusion tensor imaging(DTI) hardware/software techniques of method are visualized in all kinds of ms diseases, yet DTI-parameters vary consistent with MS-phenotype, i.e., physiological (the MS-sub types determine distinctive diffusivity patterns/or signatures).²⁴ Hence, diffusion signs characterize significant markers-of phenotypic MS. Furthermore, amalgamation of diffusion procedures and measurements plus predictable imaging such as CAT and MRI findings and clinical development cases (of patients) gives rise to harmonizing data and info over the kinds of distinct pathological impairment along with and consistent with the kind of multiple sclerosis, thus diffusion tensor imaging procedures and measurements recognized as clinico-prognostic biomarkers of the disease—course as well as the means of observing functional (anatomical—structural) variations or vicissitudes over the (period of) time.^{5,25–28}

2. Aims and Objectives

The objective was to evaluate and rate the correlation (at what percentage level) amongst the clinico-radiological radiological (i.e., both clinical— and radiological—findings) throughout (for the duration of) revert in relapsing remittent (RR) MS-multiple sclerosis diseased subjects.

3. Materials and Methods

Thirty subjects with their mean—value($\pm$ SD) of 28.27($\pm$ 6.85) years (age ranging as of 18-40), male - female, who were diagnosed as R-RMS (as per Mc Donald criterion). DTI/f-MRI tools were applied for finding the brain's anatomical/structural at micro-nano-levels and functional changes underlying the clinical manifestations- of MS⁹⁻¹⁵. Following the Helsinki principles, approval accomplished through ethical committee at a tertiary care hospital in south India. The diseased individual subjects (i.e., patients) were informed and written consent was taken.²⁰

All the diseased were eliminated as of diseases like brain parenchymal as brain—tumors, vasculitis, small vessel diseases, memory problems (cognitive dementia and impairment) and speech problems like axial-symptoms (freezing of gait, etc.), also brain—strokes. Hepatic—like liverwort's, renal-subjects plus other issues and other kinds of SM. The individuals who are contra indicated to accomplish and to underwent imaging modalities were comprised as those through intra ocular metal titanium (i.e.,metallic) external-body, cardiac—pacemakers, claustrophobic-subjects or those who decline from testing. All the thirty individuals were subjected to full the record conversation, comprehensive medical neural testing through the evaluation of medically disable with expanded-disability status-scale designated with “EDSS”, comprehensive testing's of neurological through the detection of pretentious neural-system of every individual-subject any motor, sensory (or motor-sensory, sensory motor), cerebellar, visual, brain—stem or spinal warmth and imaging testing's (like CAT, MRI) containing predictable M R I tests comprising T1, and T2 weighted, feel, disparity(contrast) images in axial, sagittal and coronal planes, also DT-imaging.

Imaging was done while subjects in horizontal-position (i.e., supine) by applying a head—coil through head held in a non-aligned (or neutral)position. The data acquired as of elegance-images, T1 and T2, the diffusion weighted-images (WI) plus T1-weighted through the contrast—images, the amount of lesions (in numbers), expansion plus signature—patterns of augmentation were acquired—stored (Figure 1). Similarly, DTI-factors and/parameters were computed and/or estimated.

3.1. Sample Size Computation of size of the samples

Thirty individuals with their mean—value($\pm$ SD) of 28.27($\pm$ 6.85) years (age ranging as of 18-40), male - female, who were diagnosed as R-RMS (as per Mc Donald criterion).

3.2. Clinico—statistical analysis

Clinico-statistics were done through software, i.e., SPSSversion27, Shapiro-wilks testing and histograms were employed to estimate the normalcy of data distribution. The quantitative-data (i.e., of para—metric) were showed as means (μ) plus standard deviations (SD's) plus the data was evaluated through the singular (sole) student t – test. The quantitative-data (i.e., of non—parametric) was displayed as standard-median (mean-average) plus inter quartile-range(IQR) plus the data was explored using the test of “Mann-Whitney-test”. The frequency and percentage variables are shown plus examined by the statistical Chi—square(χ^2) test with χ^2 -value (9.8) with two degree of freedom (statisticall significant ($p \leq 0.0279$) and/or Fisher's—test (i.e., fisher's exact) whilst applicable. Note: a two-tailed P-value< 0.05 was contemplated statistically-significant which is a standard (Pearson's) value.

4. Findings

All the thirty individual subjects and their age ranging as of 18 - 40years with the mean—value ($\pm$ SD) of 28.27($\pm$ 6.85) years. There were ten males with (~33.32%) and twenty with (~66.70%) females. There were six reverts seen in five subjects. Nearly circa ~ two subjects(~33.32%) established, i.e., developed the reverts in the manner-of optic—neuritis, three subjects with the weakness of the motor(motoric weakness ~50%) and one (~16.67%) with relapse with cerebellar symptoms. Four subjects had one relapse (approximately ~80%) and one had two-relapses (~20%). The time-of-revert ranged as of two-to-sixteen weeks with a mean-value ($\pm$ SD) of nine ($\pm$ 4.47) weeks, six were escalated from their treatment (~20%), two were because of clinical progression(~33.33%), three were because of radiological progression(~50%) and one was conceived-pregnant(~16.67%). EDSS score encompassed through study was drastically greater following one and two-years than electrical-baseline, i.e., zero-line and ($P < 0.001$). Pyramidal features (symptoms) affection in twenty (~66.67%), cerebellar in four (~13.33%), cervical cord affection in twelve (~40%), visual affection in eight (~26.67%), sphincteric complaint in three (~10%), brain—stem features were seen in four (~13.33%), followed by the sensory-system affection in sixteen (~53.33%) subjects. Seven were with extreme lesional-weight as the amount of lesion >9lesions (~33.33%). Lesions were widened to cervical-cord were observed in nine (~30%), peri ventricular in twenty-four (~80%), juxta-cortical's were observed in twelve (~40%) plus infra tentorial examined in six (~20%), all the computational values are given in the following Table1.

The mean diffusivity over the corpus—callosum(CC) was slightly altered (above average) following one year,

Table 1: Data demographics, clinical-revert, remedy acceleration, EDS-score plus clinical-exam (affected system), lesional-weight plus increase of lesions in M R I.

Demographic data			Subjects (n=30)
	Age (years)		28.27 ± 6.85
Gender	Male		10 (33.33%)
	Female		20 (66.67%)
Marital-status	Single		8 (26.67%)
	Married		22 (73.33%)
Clinical relapse and treatment escalation			
	Number of patients who changed treatments		6 (20%)
Causes	Clinical progression		2 (33.33%)
	Radiological progression		3 (50%)
	Others (pregnancy)		1 (16.67%)
	Relapse during study		6 (20%)
Kind of relapse	Optic neuritis (visual)		2 (33.33%)
	Pyramidal (motor)		3 (50%)
	Cerebellar		1 (16.67%)
Number of relapses	One		5 (83.33%)
	Two		1 (20%)
Time of relapse (weeks)			9 ± 4.47
EDSS score	Electrical-baseline	1(0 - 2)	
	After 1 year	1.5(1 - 2)	P value <0.001*
	After 2 years	2(1 - 3)	P value <0.001*
Affected system	Pyramidal		20 (66.67%)
	Cerebellar		4 (13.33%)
	Cervical		12 (40%)
	Visual		8 (26.67%)
	Sphincteric		3 (10%)
	Brain-stem		4 (13.33%)
	Sensory		16 (53.33%)
Lesional load	High lesional load (≥9)		7 (23.33%)
	Low lesional load (<9)		23 (76.67%)
Extensions	Cervical cord		9 (30%)
	Periventricular		24 (80%)
	juxta cortical		12 (40%)
	infratentorial		6 (20%)

Data:mean±SD, frequency (in %) or median (IQR). *: significant as P<0.05.

and two-years plus at revert linked to electrical-baseline, the zero-line.

The tiny an isotropy at the CC was meaningfully<1year, also at revert equated to electrical-baseline (P<0.05) which was slightly discrete following two-years matched to the electrical-baseline, i.e., zero-line, and the mean—diffusivity in the region of right hemisphere was meaningfully greater following two-years(P<0.05) whilst was irrelevantly altered following the year plus at revert evaluated to the zero-baseline.

Insignificant an-isotropy was meaningfully smaller following a year (P<0.05) whilst was unimportantly changed following two-years also at revert matched to zero-baseline. On left hemisphere of brain– stem, the fractional anisotropy was meaningfully lesser following a year (P<0.05) which was trivially altered following two-years plus at revert judged to baseline/zero-line.

5. Discussion

Nearly quarter century ago, researchers discovered the type a cell called T-cell in human beings which suppresses the immune-system. Then, later on researchers found that these cells, the regulatory T-cells, when defective, are an underlying cause of autoimmune disease - a chronic inflammatory/demyelinating and neurodegenerative disease of the central nervous system, particularly multiple sclerosis (the MS). Yet, for many years, the mechanism behind this dysfunction has remained unclear (the MS).

The multiple sclerosis is a constant provocative, inflammatory, seditious, de myelinating also neuro degenerative disease of CNS. It is one of the commonest indicating cause-of non-traumatic debility (infirmary) in youth as well as upper-middle-aged entities.⁶

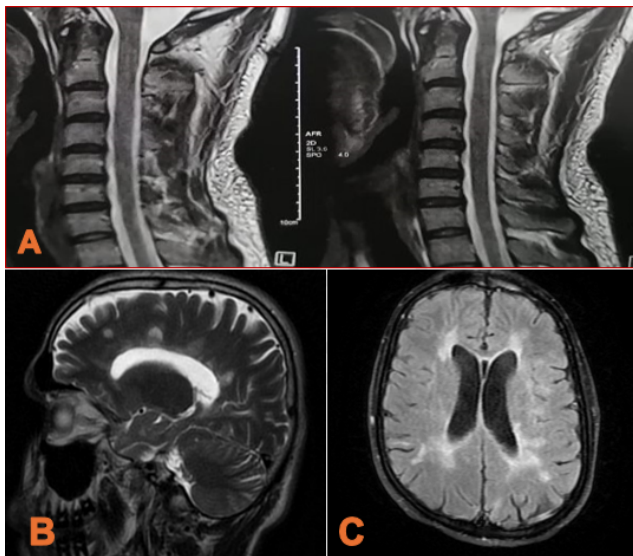

Figure 1: The imaging of relapsing-remitting (RR) MS in a young male diseased-subject identified displaying the T2-film sagittal) over the cervical-spine presenting no irregular cord-lesions (A); T2-film(sagittal) over the brain displaying the de myelinating signs vertical to the CC (B), and Axial STIR-film exposing the de myelinating signs over peri ventricular zone(depicted in this C-film).

Subjects involved in this study has had multi-system-affection(MSA), and we found that pyramidal (i.e., motor, or motoric level) affection was present in twenty subjects(66.70%), cerebellar-features within four (13.33%), cervical-cord-affection twelve(40%), eight visual-affectations(26.70%), sphincteric—complaint in three (10%), brain-stem features in four (13.32%) followed by sensory—affection in sixteen (53.32%) subjects. The motoric as well as the sensory—feature-symptoms were top findings clinically in these subjects. Our findings are consistent with the findings of the other studies.

Whilst the follow—up period of study, the clinic-relapse appeared in six studies (20%). Two subjects (33.33%) established deterioration within the form of optic—neuritis, three (50%) advanced degeneration in motoric-weakness plus one subject (16.70%) got degeneration within cerebellar-manifestation forms. Four subjects had (80%) advanced a single deterioration plus one subject had (20%) resulted two deteriorations. The duration-of-relapse ranging (2-16) weeks by the mean—value($\pm$ SD) of 9 ($\pm$ 4.47) weeks.

Investigations are needed more for predicting the progress of multiple—sclerosis, the usual imaging such as the magnetic resonance imaging M R I might assist for predicting the progress of MS. Diffusion tensor imaging modality, i.e., DTI might detect the micro—anatomical structural levels alterations/variations, thus it can envisage progression clinically (deterioration as well as infirmity) and thus it is directed to smear this study over the large number of multiple sclerosis subjects and for other phenotypic

for the longer duration plus the usage of diffusion tensor imaging technique.

6. Conclusions

The imaging tools (i.e., DTI/MRI/f-MRI tools) giving insights at the brains anatomical/structural at micro-nano-levels and functional changes underlying the clinical manifestations-of MS. Our findings features and pinpoints also highlights composite connections amid lesion issue, neural-deficits, also grey-matter (integrity) reliability that develops throughout the disease-course.

7. Source of Funding

None.

8. Conflict of Interest

None.

References

1. Ananthavarathan P, Sahi N, Chard DT. An update on the role of magnetic resonance imaging in predicting and monitoring multiple sclerosis progression. *Expert Rev Neurother*. 2024;24(2):201–16.
2. Rocca MA, Margoni M, Battaglini M, Eshaghi A, Iliff J, Pagani E, et al. Emerging Perspectives on MRI Application in Multiple Sclerosis: Moving from Pathophysiology to Clinical Practice, RNSA. *Radiology*. 2023;307(5):e221512. doi:10.1148/radiol.221512.
3. Amin M, Gerami R, Shekarchi B, Azimi A, Asadi B, Bagheri H, et al. Changes in diffusion tensor imaging indices in basal ganglia and thalamus of patients with Relapsing-Remitting Multiple Sclerosis and relation with clinical conditions: A case-control study. *Eur J Radiol Open*. 2023;10:100465. doi:10.1016/j.ejro.2022.100465.
4. Sbardella E, Tona F, Petsas N, Pantano P. DTI Measurements in Multiple Sclerosis: Evaluation of Brain Damage and Clinical Implications. *Mult Scler Int*. 2013;p. 671730. doi:10.1155/2013/671730.
5. Nistri R. Advanced MRI Techniques: Diagnosis and Follow-Up of Multiple Sclerosis. *Diagnostic*. 2024;14(11):1120. doi:10.3390/diagnostics14111120.
6. Jianfeng B, Tu H, Li Y, Sun J, Hu Z, Zhang F, et al. Diffusion Tensor Imaging Revealed Microstructural Changes in Normal-Appearing White Matter Regions in Relapsing-Remitting Multiple Sclerosis. *Front Neurosci*. 2022;16:837452. doi:10.3389/fnins.2022.837452.
7. Hartmann A, Noro F, Bahia PRV, Fontes-Dantas F, Andreuololo RF, Lopes FCR, et al. The clinical-radiological paradox in multiple sclerosis: myth or truth? *Arq Neuropsiquiatr*. 2023;81(1):55–61.
8. Mohamed AAB, Algahalan HA, Thabit MN. Correlation between functional MRI techniques and early disability in ambulatory patients with relapsing-remitting MS. *Egypt J Neurol Psychiatry Neurosurg*. 2022;58:20. doi:10.1186/s41983-022-00457-x.
9. Siger M. Magnetic Resonance Imaging in Primary Progressive Multiple Sclerosis Patients. *Clin Neuroradiol*. 2022;32(3):625–41.
10. Inglesse M, Bester M. Diffusion imaging in multiple sclerosis: research and clinical implications. *NMR Biomed*. 2010;23(7):865–72.
11. Mcginley MP, Goldschmidt C, Rae-Grant AD. Diagnosis and Treatment of Multiple Sclerosis: A Review. *JAMA*. 2021;325(8):765–79.
12. Mahad DH, Trapp BD, Lassmann H. Pathological mechanisms in progressive multiple sclerosis. *Lancet Neurol*. 2015;14(2):183–93.
13. Huang WJ, Chen WW, Zhang X. Multiple sclerosis: Pathology, diagnosis and treatments. *Exp Ther Med*. 2017;13(6):3163–6.

14. Thompson A, Banwell BL, Barkhof F, Carroll WM, Coetzee T, Comi G, et al. Diagnosis of multiple sclerosis: 2017 revisions of the McDonald criteria. *Lancet Neurol.* 2018;17(2):162–73.
15. Razeq A, El-Serougy L, Abdelsalam M, Gaballa G, Talaat M. Differentiation of residual/recurrent gliomas from postradiation necrosis with arterial spin labeling and diffusion tensor magnetic resonance imaging-derived metrics. *Neuroradiology.* 2018;60(2):169–77.
16. Correia I, Cunha C, Bernardes C, Nunes C, Macário C, Sousa L, et al. Prevalence, Incidence, and Mortality of Multiple Sclerosis in Coimbra, Portugal. *Neuroepidemiology.* 2024;58(1):57–63.
17. Eissa A, Menecie T, Massoud H, Abboud MA, Rashad MH. Disability status among multiple sclerosis patients in relation to clinical features and switched drugs. *JRecent Adv Med.* 2022;3(1):60–6.
18. Nazareth TA, Ravaa AR, Polyakova J, Waltrip RW, Zerkowskib KB, Herbert LB, et al. Relapse prevalence, symptoms, and health care engagement: patient insights from the Multiple Sclerosis in America 2017 survey. *Mult Scler Relat Disord.* 2018;26:219–34.
19. Giovannoni G, Boyko A, Correale J, Edan G, Freedman MS, Montalban X, et al. Long-term follow-up of patients with relapsing multiple sclerosis from the CLARITY/CLARITY Extension cohort of CLASSIC-MS: An ambispective study. *Mult Scler.* 2023;29(6):719–30.
20. Figueira GMA, Soares PV, Silveira RG, Figueira FFA. Stable" vs. "silent progressive multiple sclerosis": a real-world retrospective clinical imaging Brazilian study. *Arq Neuropsiquiatr.* 2022;80(4):405–9.
21. Pongratz V, Bussas M, Schmidt P, Grahl S, Gasperi C, Hussein ME, et al. Lesion location across diagnostic regions in multiple sclerosis. *Neuroimage Clin.* 2023;37:103311. doi:10.1016/j.nicl.2022.103311.
22. Kolasa M, Hakulinen U, Brander A, Hagman S, Dastidar P, Elovaara I, et al. Diffusion tensor imaging and disability progression in multiple sclerosis: A 4-year follow-up study. *Brain Behav.* 2019;9(1):1194. doi:10.1002/brb3.1194.
23. Kato S, Hagiwara A, Yokoyama K, Andica C, Tomizawa Y, Hoshino Y, et al. Microstructural white matter abnormalities in multiple sclerosis and neuromyelitis optica spectrum disorders: Evaluation by advanced diffusion imaging. *J Neurol Sci.* 2022;436:120205. doi:10.1016/j.jns.2022.120205.
24. Valdés CD. Diffusion tensor imaging tractography reveals altered fornix in all diagnostic subtypes of multiple sclerosis. *Brain Behav.* 2020;10(1):1514. doi:10.1002/brb3.1514.
25. Aboulwafa M, Nasra FMA, Abboud MAM, Rashad MH, Seddik MI. Correlation between central nervous system damage and clinical disability in a sample of Egyptian multiple sclerosis patients. *Al-Azhar Med J.* 2019;48:323–34.
26. Elshafey R. Rating neurologic impairment in multiple sclerosis: an expanded disability status scale (EDSS). *Neurology.* 1983;33(11):1444–52.
27. Valsasina P. Mean diffusivity and fractional anisotropy histogram analysis of the cervical cord in MS patients. *Neuroimage.* 2005;26(3):822–8.
28. Sigal T. Diffusion tensor imaging of corpus callosum integrity in multiple sclerosis: correlation with disease variables. *J Neuroimaging.* 2012;22(1):33–7.

Author biography

Venkateshwarla Rama Raju, Professor

Cite this article: Raju VR. Is there any connexion amid clinico-radiological outcomes in r-RMS diseased conditions: A study with DTI and MR Imaging – Part I. *IP Indian J Neurosci* 2024;10(3):147-152.